

β-sitosterol protects against cisplatin-induced nephrotoxicity through amelioration of ovidative stress in rate

# oxidative stress in rats

Atheer Abbas Yaseen Al-Fatlawi<sup>\*1</sup>, Aws Rassul Hussain Al-Salih<sup>2</sup>, Mohammed Abdul Reda Yassen<sup>3</sup>

# Abstract

Kidney damage is a major concern related with Anti-malignancy drugs. It is well established that overproduction of reactive oxygen species plays vital role in progress of the pathogenesis of nephrotoxicity. The aim of this study is investigated the modulatory effect  $\beta$ -sitosterol (BT) on cisplatin (CP) that induced nephrotoxicity by targeting oxidative stress and biochemical parameters for kidney function markers in rats. Following a single dose of cisplatin (CP) an intraperitoneal (7.5 mg/kg BW) at seventh day group II,III and  $\beta$ -sitosterol (BT) 5 ml/kg was administered for 10 days group I,III, IV, after decapitation of the rats, trunk blood was obtained, and the kidney tissue was removed for the measurement of xanthine oxidase, lipid peroxidation,  $(H_2O_2)$  generation and antioxidant enzymes, like, catalase, glutathione reductase and glutathione peroxidase kidney function markers like serum creatinine and BUN, further examination for histopathological changes. Cisplatin (CP) administration group was increased the glutathione depletion, xanthine oxidase and lipid peroxidation activity and decrease in (glutathione reductase, catalase and glutathione peroxidase) and phase-II detoxifying (quinone reductase and glutathione-S- transferase) enzymes activities significantly (p<0.05) when compared with the control, histological findings provide same the protective effects of  $\beta$ sitosterol (BT) against cisplatin (CP) induced acute nephrotoxicity. In conclusions; the current study revealed  $\beta$ -sitosterol (BT), through its antioxidant actions, alleviates cisplatin-induced oxidative damage, which suggests that  $\beta$ -sitosterol (BT) may be of the apeutic benefit when used with cisplatin.

**Keywords**: β-sitosterol; kidney; cisplatin; oxidative stress

*Corresponding Author email: atheer.alfatlawi@jmu.edu.iq
<sup>1</sup> Department of Pharmacology, Collage of Medicine, Jabir Ibn Hayyan University
<sup>2</sup> Department of Pathology and Forensic Medicine, College of Medicine, Al-Qadisiyah University
<sup>3</sup> Department of Clinical Laboratory Science, College of Pharmacy, Al-Qadisiyah University
Received 30 August 2017, Accepted 11 October 2017, Available online 16 November 2017
This is article distributed under the terms of the Creative Commons Attribution License
(http://creativecommons.org/licenses), which permits unrestricted use, distribution, and reproduction in any
medium, provided the original work is properly cited. Copyright © 2017 AA

# Introduction

Cisplatin (CP) is chemotherapeutic drugs that used as treatment of several of genitourinary cancers like, testicular, ovarian and bladder cancers [1]. Active metabolites of (CP) interferes with DNA replication, which kills the fastest proliferating cells, DNA and RNA synthesis through inhibits DNA synthesis; crosslinking; guanine N7 site which is eventually lead to arrested cellular homeostasis [2,3]. Cisplatin (CP) not only targets cancer cells but also normal proliferating cells caused down regulation of normal cell proliferation, genomic instability, overproduction of different reactive toxic moieties and necrosis [4]. Cisplatin (CP) induced hepatotoxicity is a complex process characterized by direct damage to major cellular macromolecules, generation of reactive oxygen species (ROS) [5, 6]. in spite of endogenous antioxidant systems such catalase (CAT), glutathione peroxidase (GPx) and superoxide dismutase (SOD) can prevent toxic and damage effects of (ROS) however, overcome reactive oxygen species may be resulting from cisplatin, a natural antioxidant defences of liver cells and lead to inhibition of the lipid peroxidation and prevention hepatotoxicity [7, 8]. The exact etiopathogenesis of kidney damage is not well elucidated but the impact of oxidative stress has been well documented in toxic manifestations and disease pathphysiology caused by antineoplastic medicine [9,10]. Exaggerated reproduction of reactive oxygen species ROS by antineoplastic medicine causes change of cellular big molecules resulting in inhibit activity of the regulators of normal cellular function [11, 12]. Although use of antineopalstic drugs for the treatment of cancer patients commonly approach is associated with adverse side effects [12]. This study is an attempt to address the issue of nephrotoxicity

accompany antineoplastic drugs, attention has been given to combination therapy with natural or synthetic agents, such as antioxidants, plant derived compounds [13,14].  $\beta$ -sitosterol (BT) is a well-known lipid-soluble cellular antioxidant and freeradical scavenger which protects cellular integrity from various toxic moieties. Importance of (BT) for proper cellular and biological functioning makes it an essential nutrient [15,16]. The biological functions of including antioxidant, β-sitosterol antidiabetic and hepatoprotective efficacies have been reported [17,18].  $\beta$ -sitosterol have antioxidant, chemopreventive and chemotherapeutic effective in different cancer types [19]. β-sitosterol has many reports have noted that it an antiinflammatory and anti-carcinogenic agent during promotion/progression stage of colon cancer [20]. Various preclinical and clinical findings demonstrate that  $\beta$ -sitosterol (BT) has strong extenuative potential against the pathogenesis of various human diseases [21]. In this paper, we explore the possibility to investigate the modulatory action of  $\beta$ sitosterol (BT) on cisplatin (CP) induced nephrotoxicity in rats by analyzing biochemical and histological parameters.

## **Materials & Methods**

#### Experimental design

Twenty mature male rats have (6-8) weeks old and have weight (150-200 gram) were

taken from Kufa University, Veterinary college, the male Rats were housed at temperature (25  $^{0}$ C) and (12) hour light/ (12) dark cycles and were supply by pellet diet with pure water. Before starting by the treatment, the rats were left at normal climate for (7) days. The animals parted randomly to four group, each group consist from five animals, the effective of treatment by  $\beta$ -sitosterol on oxidative stress that induce by Cisplatin s and nephrotoxicity responses in the kidney, the four groups were placed in many of the cages and provide several doses as:

Group I (Control group) administrated normal saline from days once for 10 days. Group II was given a cisplatin (one injection) (7.5 mg/kg/BW-intraperitoneally) at day of seventh according to Rehman *et al* [22]. Groups IV received  $\beta$ -sitosterol (5 ml/kg) administrated orally body weight daily one dose each 10 day according to Malini *et al* [23]. Group III received both cisplatin (CP) and  $\beta$ -sitosterol (BT) treatments as previously indicated.

### Preparation of subcellular fluid

According to Ayako and Fridovich, 2002 [24] distilled water contains Kidney tissues even it become pink color. glass tissue grinder uses to homogenized theses tissue then adding sucrose (0.88 M) and washing and re-suspension then cooled ultracentrifuge was use for homogenates were fractionated for obtaining subcellular fluid according to methods of [24].

Estimation of MDA formation

According to Wright et al. [25] the lipid peroxidation was prepared.

Assay for glutathione-S-transferase activity According to [26] the Glutathione-Stransferase was prepared.

Estimation of reduced glutathione

According to [27] The GSH in kidney was done.

Glutathione reductase activity assay

Estimated depend on the method of [28].

Catalase activity assay

Catalase activity was measured by the method of [29].

Xanthine oxidase activity assay

The activity of xanthine oxidase was estimated by the method of Stripe and Della Corte [30].

LDH activity

Estimated by in serum according to the method of [31].

Quinone reductase activity assay

According to Benson et al. [32] the quinone reductase was estimated.

Creatinine level

According to Hare [33] Creatinine was done preparation.

#### Blood urea nitrogen (BUN) level

According to Kanter [34] was preparing BUN.

# Protein estimation

Concentration of the protein all the samples was estimate depend on Lowry et al. [35].

# Histological investigation

In histopathlological change of the kidney tissue placed and fixed in (10%) buffered formalin solution at  $48^{\circ}$ C as [36].

All groups are submitted to applying the mean  $\pm$  standard error. The Differences significance among the groups, where analyzed by (ANOVA) test and submitted to comparisons of minimum criterion and tukey–Kramer multiple test at (p < 0.05) [37].

## Statistical analysis

# Results

## Table 1

Treatment groups	GSH (nmol GSH/g tissue)	GST (nmol CDNB conjugate formed/ min/mg protein)	GR (nmol NADPH oxidized/min/ mg protein)
Group I vehicle only	$0.35 \pm 0.03$	121.4 ± 1.90	205.3 ± 2.61
Group II cisplatin only	$0.20 \pm 0.01^{\#\#}$	71.32 ± 2.35***	117.1 ± 2.11***
Group III β-sitosterol+ cisplatin	$0.33 \pm 0.05^{***}$	86.41 ± 7.3##	143.4 ± 2.61#
Group IV β-sitosterol only	0.38 ± 0.04	124.3 ± 3.20	187.4 ± 7.51

Results of pretreatment of  $\beta$ -sitosterol on GR, GST and GSH on cisplatin induced renal redox imbalance.

The data represent, mean  $\pm$  SE, each group consist from (5) animals, there are significant difference with group (1) (\*\*\*P<0.002). There are significant differences from cisplatin treated group (# P<0.03 and ## P<0.004).  $\beta$ -sitosterol (5) mg/kg, body weight.

## Table 2

Results of pretreatment of  $\beta$ -sitosterol on Xanthine Oxidase, Catalase, and Lactate dehydrogenase on cisplatin induced renal redox imbalance.

Treatment groups	Catalase (nmol H <sub>2</sub> O <sub>2</sub> consumed/ min/mg protein)	XO (lg uric acid/min/mg protein)	LDH (nmol NADH oxidized/min/mg protein)
Group I vehicle only	35.56 ± 1.23	$0.405 \pm 0.013$	211.4 ± 16.31
Group II cisplatin only	21.30 ± 1.30***	0.656 ± 0.12***	349.50 ± 7.31***
Group III β-sitosterol+ cisplatin	31.24 ± 3.11###	0.467 ± 0.027##	269.41 ± 22.34##
Group IV $\beta\text{-sitosterol}$ only	36.71 ± 2.32	$0.403 \pm 0.035$	193.1 ± 7.1

The data represent, mean  $\pm$  SE of each group consist from (5) animals. There is significant difference with group (1) (\*\*P<0.03). There is significant difference from cisplatin treated group (#P<0.004 and ##P<0.001).

#### Table 3

Results of pretreatment of  $\beta$ -sitosterol on Quinone Reductase, Creatinine and BUN on cisplatin induced renal redox imbalance.

Treatment groups	QR (nmol NADPH oxidized/min/mg protein)	Creatinine (mg/100 ml) IU/l	BUN (mg/100 ml) IU/1
Group I vehicle only	251.6 ± 5.11	1.784 ± 0.11	34.91 ± 2.32
Group II cisplatin only	122.8 ± 31.72***	2.871 ± 2.37***	44.37 ± 2.84***
Group III β-sitosterol+ cisplatin	182.7 ± 41.26###	1.981 ± 0.28##	38.78 ± 1.13##
Group IV β-sitosterol only	259.4 ± 3.94	1.773 ± 0.41	36.82 ± 3.53

The data represent, mean  $\pm$  SE of each group consist from (5) animals. There is significant difference with group (1) (\*\*P<0.004). There is significant difference from cisplatin treated group (#P<0.03 and ##P<0.005).  $\beta$ -sitosterol 5 mg/kg. b wt.

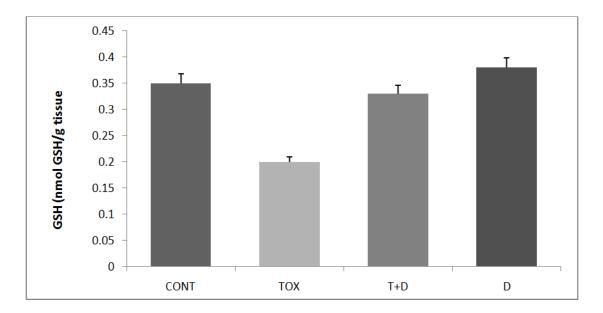

### Figure. 1

CONT = Saline Only, TOX = CP Only, D + T = CP + BT, D = BT Only

Effect of BT pre-treatment on renal GSH induced by CP, the values represent mean $\pm$ SEM. MDA content was significantly (P  $\leq 0.05$ ) if compared with control group. BT=  $\beta$ -sitosterol, CP = Cisplatin.

#### Atheer Abbas Yaseen Al-Fatlawi / Muthanna Medical Journal 2017; 4(2):60-74

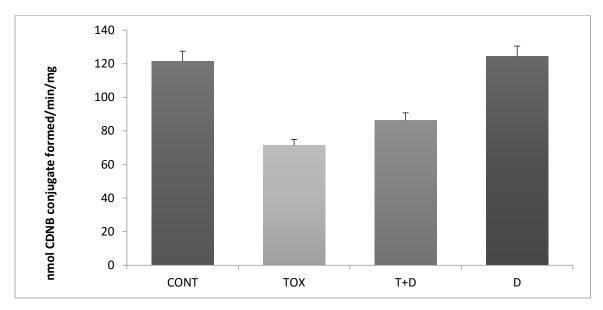

## Figure 2.

CONT = Saline Only, TOX = CP Only, D + T = CP + BT, D = BT Only

Effect of BT pre-treatment on renal GST induced by CP. the values represent mean $\pm$ SEM. MDA content was significantly (p  $\leq 0.05$ ) if compared with control group. BT=  $\beta$ -sitosterol, CP = Cisplatin.

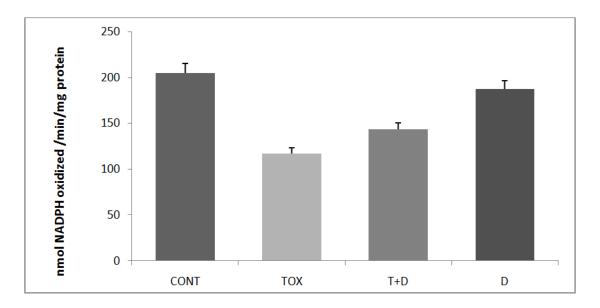

### Figure 3.

CONT = Saline Only, TOX = CP Only, D + T = CP + BT, D = BT Only

Effect of BT pre-treatment on renal GR induced by CP. the values represent mean $\pm$ SEM. MDA content was significant (P  $\leq 0.05$ ) if compared with control group. BT=  $\beta$ -sitosterol, CP = Cisplatin.

#### Atheer Abbas Yaseen Al-Fatlawi / Muthanna Medical Journal 2017; 4(2):60-74

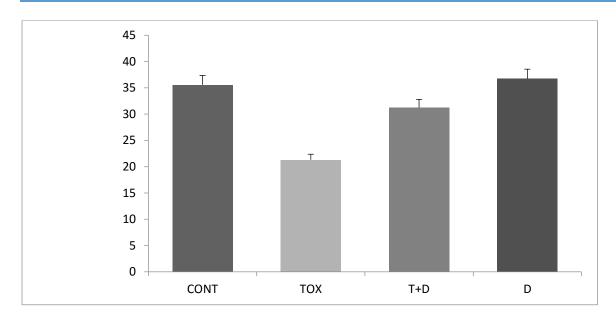

#### Figure 4.

CONT = Saline Only, TOX = CP Only, D + T = CP + BT, D = BT Only

Effect of BT pre-treatment on renal Catalase induced by CP. the values represent mean±SEM. MDA content was significant ( $P \le 0.05$ ) if compared with control group. BT=  $\beta$ -sitosterol, CP = Cisplatin.

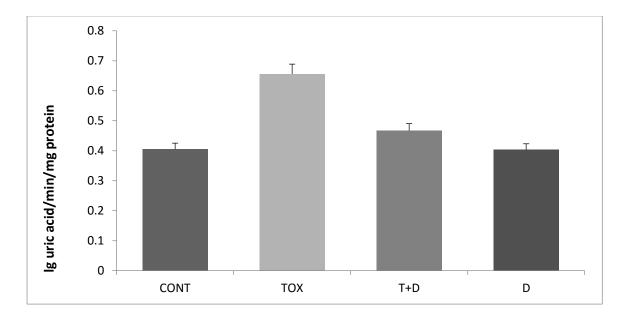

## Figure 5

CONT = Saline Only, TOX = CP Only, D + T = CP + BT, D = BT Only

Effect of BT pre-treatment on renal Xanthine Oxidase induced by CP. the values represent mean  $\pm$  SEM. MDA content was significant (p  $\leq 0.05$ ) if compared with control group. BT=  $\beta$ -sitosterol, CP = Cisplatin.

#### Atheer Abbas Yaseen Al-Fatlawi / Muthanna Medical Journal 2017; 4(2):60-74

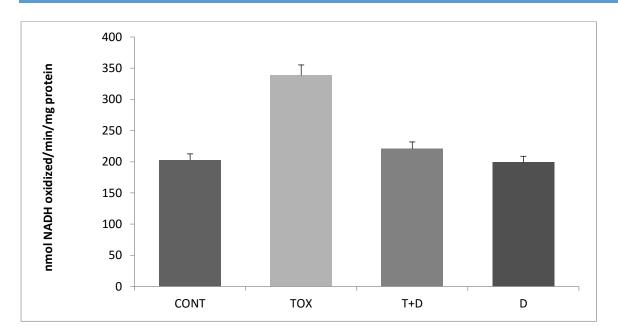

#### Figure 6.

CONT = Saline Only, TOX = CP Only, D + T = CP + BT, D = BT Only

Effect of BT pre-treatment on renal Lactate dehydrogenase induced by CP. the values represent mean $\pm$ SEM. MDA content was significant (p  $\leq$  0.05) if compared with control group. BT=  $\beta$ -sitosterol, CP = Cisplatin.

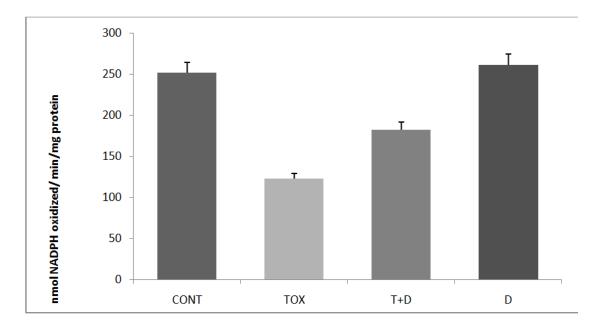

## Figure 7.

CONT = Saline Only, TOX = CP Only, D + T = CP + BT, D = BT Only

Effect of BT pre-treatment on renal Quinone Reductase induced by CP. the values represent mean $\pm$ SEM. MDA content was significant (p  $\leq 0.05$ ) if compared with control group. BT=  $\beta$ -sitosterol, CP = Cisplatin.

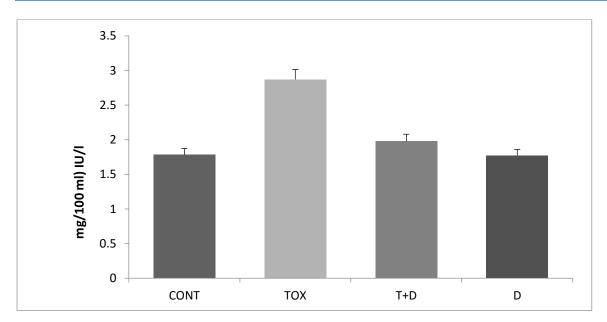

### Figure 8.

CONT = Saline Only, TOX = CP Only, D + T = CP + BT, D = BT Only

Effect of BT pre-treatment on renal Creatinine induced by CP. the values represent mean±SEM. MDA content was significant ( $p \le 0.05$ ) if compared with control group. BT=  $\beta$ -sitosterol, CP = Cisplatin.

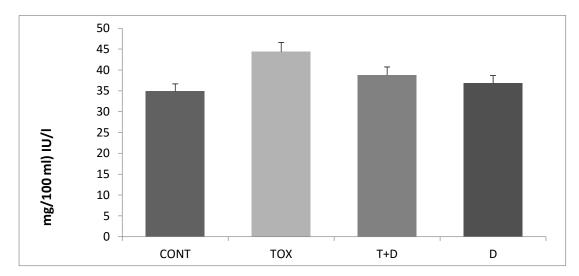

### Figure 9.

CONT = Saline Only, TOX = CP Only, D + T = CP + BT, D = BT Only

Effect of BT pre-treatment on renal Blood Urea Nitrogen induced by CP. the values represent mean $\pm$ SEM. MDA content was significant (p  $\leq 0.05$ ) if compared with control group. BT=  $\beta$ -sitosterol, CP = Cisplatin.

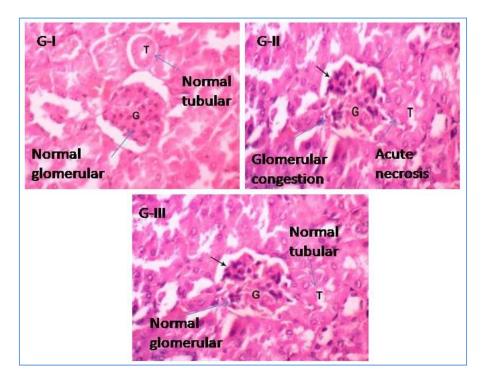

#### Figure 10.

Photomicrographs (magnification E 400x), the kidney tissue showed glomerular and tubular histology are normal and in both in cortical and medullary region in control group. Representatively, CP (7.5 mg/kg b. wt.) treated was found to cause severe interstitial edema, glomerular and peritubular necrosis (group II), as compared with control (group 1). The histological features demonstrated marked a significant a reduction in renal injury in group (3), if compared with (group 2). pre-treatment of BT (5 mg/kg b wit) was shown no any a significant change in group IV, as compared with control (group I).

Table 1 depicts the effect of  $\beta$ -sitosterol (BT) pre-treatment with cisplatin (CP) induced alterations in reduced glutathione (GSH) content and its redox cycle. Treatment with cisplatin result in the reduction of renal reduced glutathione, glutathione S-transferase and Glutathione reductase significantly (p<0.002), while  $\beta$ -sitosterol treated groups showed restoration of glutathione redox cycle enzymes and GSH levels. The effect of  $\beta$ -sitosterol (BT) on cisplatin (CP) results decrease activities of antioxidant enzymes in kidney, as the

Table 2. Like catalase, xanthine oxidase and lactate dehydrogenase if compare with first group. Treatment with  $\beta$ -sitosterol (BT) at the lower dose of 5 mg/kg body weight caused recovery of the above enzymes significantly (p<0.004), as compared with the cisplatin treated group. Table 3 shows that  $\beta$ -sitosterol (BT) treatment enhances of Quinone Reductase, the activity Creatinine and BUN; susceptibility of renal microsomal membrane for iron-ascorbate induced lipid peroxidation and H<sub>2</sub>O<sub>2</sub>, as compared to controls. when treated by

Cisplatin (CP) results reduction in Quinone Reductase activity, Creatinine and BUN; and lipid peroxidation in renal microsomal significantly (P<0.001), whenever compare with cisplatin group. Examination of Histopathological of kidneys tissue in rats revealed glomerular and tubular histology are normal in cortical and medullary region in first group. CP (7.5 mg/kg b. wt.) cisplatin (CP) treated group was found to cause extremely severe interstitial edema, glomerular and peritubular necrosis as shown (Figure 4), the morphological showed widespread degeneration of swelling, necrosis and tubular congestion. In contrast, renal sections obtained from rats, pre-treated with  $\beta$ -sitosterol (BT) (5 mg/kg b wit), the histological features demonstrated significant marked а reduction in renal injury in group III as presented (Figure 4),  $\beta$ -sitosterol (BT) treated group IV (5 mg/kg b wit) was not showing any a significant change.

## Discussion

Over the past five decades cisplatin (CP) being used as an antineoplastic agent via alkylating addiction with DNA [38]. It has limited myelosuppression, hepatotoxicity, nephrotoxicity and ototoxicity. cisplatin (CP) has ability to accumulate in mitochondria, cytosol, microsomes and nuclei, at the high dose. Nephrotoxicity is a predisposing factor to the development of kidney filter [39,40]. In our paper, the focus of attention on employed of biochemical parameters with histopathology finding was seen after cisplatin (CP) treatment in rodent models, which is much earlier finding of its effect of nephrotoxic [41,40]. The Kidney tissue damage by oxidative stress is closely associated with the pathogenesis of cisplatin induced acute nephrotoxicity. Previous studies indicate that oxidative stress that occurs due to several agents is related strongly with the histopathology changes [43,44]. the cell components effected by Reactive oxygen species (ROS), including lipids, proteins, and damage their integrity. In the cell, ROS was produced by system of the xanthine oxidase, mitochondria, NADPH oxidase and pathogenesis of cisplatin (CP) induced renal injury have close association with indication formation Reactive oxygen species [45]. The experimental results showed cisplatin (CP) treatment, causes inhibit the activity of antioxidant (glutathione-Senzymes transferase, glutathione, reductase and catalase) in kidney rats. The results obtained by Afifi in [46] suggest that cisplatin (CP) treatment act to decrease of glutathione activities and reduction of antioxidative system in kidney tissue. In additon, GR and GST, were significantly restored to normal levels in levels in BT treated of CP group.

Furthermore,  $\beta$ -sitosterol (BT) treated to restore the decreased levels of QR and catalase. some early studies found cisplatin (CP) results nephrotoxicity by lipid peroxidation with a reducing cellular thiols content [47]. In this work has shown that, a clear realised raise level of LPO activity and accompany with histopathology changes like severe interstitial edema, glomerular and peritubular necrosis in the cisplatin (CP) treated group; Moreover, Previous research has demonstrated that LPO is noticeable reduce through treated with plant derived compounds [48]. This work has highlighted  $\beta$ -sitosterol (BT) pre-treated of that. cisplatin (CP) given rats significantly reduce XO and MDA activities. Complementary modification of antioxidant system was also noted. Serum kidney toxicity parameters were clearly observed, that reported in previous work [49]. In addition, GR and GST, were significantly normal levels in BT treated of cisplatin (CP) group. Furthermore,  $\beta$ -sitosterol (BT) treated to restore the decreased levels of QR and catalase, as earlier reports suggested that cisplatin (CP) induces nephrotoxicity by induced lipid peroxidation with reducing cellular thiols content [47]. In this study conduct to  $\beta$ sitosterol (BT) on cisplatin (CP) treated group significantly decreased serum toxicity parameters with main histological finding which refer to enhanced recovery of kidney

toxicity, therefore increasing an act for  $\beta$ sitosterol (BT) in altering nephrotoxicity.  $\beta$ sitosterol (BT) treated group have a significant reduced BUN, LDH and creatinine activates as comparative with cisplatin (CP) group; therefore,  $\beta$ -sitosterol (BT) modulation kidney toxicity.

In conclusion,  $\beta$ -sitosterol (BT) has attenuates the nephrotoxicity of cisplatin (CP) in rats, and might be clinically useful, further research will be required to prove molecular studies in this regard before it can be taken for clinical trials. In the present study,  $\beta$ -sitosterol (BT) showed protective effects against cisplatin (CP) induced nephrotoxicity by inhibiting oxidative stress, maintaining balance of antioxidant (enzymatic and nonenzymatic) in rodents, the nephroprotective capacity of  $\beta$ -sitosterol (BT) is possibly because of free radical scavenging and antioxidant property.

## **Conflict of interest**

The authors declare that there are no conflicts of interest.

## References

- Alli E, Sharma VB, Hartman AR, Lin PS, McPherson L. Enhanced sensitivity to cisplatin and gemcitabine in Brca1-deficient murine mammary epithelial cells. BMC pharmacology 2011;11:7.
- Gonzalez VM, Fuertes MA, Alonso C, Perez JM. Is cisplatin-induced cell death always produced by apoptosis? Molecular pharmacology 2001;59(4):657-63.

- 3. Fuertes MA, Castilla J, Alonso C, Prez JM. Cisplatin biochemical mechanism of action: from cytotoxicity to induction of cell death through interconnections between apoptotic and necrotic pathways. Current medicinal chemistry 2003;10(3):257-66.
- 4. Wozniak K, Czechowska A, Blasiak J. Cisplatin-evoked DNA fragmentation in normal and cancer cells and its modulation by free radical scavengers and the tyrosine kinase inhibitor STI571. Chemico-biological interactions 2004;147(3):309-18.
- Liao Y, Lu X, Lu C, Li G, Jin Y, Tang H. Selection of agents for prevention of cisplatin-induced hepatotoxicity. Pharmacological Research 2008;57(2):125-31.
- Mansour HH, Hafez HF, Fahmy NM. Silymarin modulates cisplatin-induced oxidative stress and hepatotoxicity in rats. J. Biochemistry & Molecular Biology 2006;39(6):656.
- Pratibha R, Sameer R, Rataboli PV, Bhiwgade DA, Dhume CY. Enzymatic studies of cisplatin induced oxidative stress in hepatic tissue of rats. European Journal of Pharmacology 2006;532(3):290-3.
- Yüce A, Ateşşahin A, Çeribaşı AO, Aksakal M. Ellagic Acid Prevents Cisplatin-Induced Oxidative Stress in Liver and Heart Tissue of Rats. Basic & Clinical Pharmacology & Toxicology 2007;101(5):345-9.
- Yousef MI, Saad AA, El-Shennawy LK. Protective effect of grape seed proanthocyanidin extract against oxidative stress induced by cisplatin in rats. Food & Chemical Toxicology 2009;47(6):1176-83.
- 10.Palipoch S, Punsawad C, Koomhin P, Suwannalert P. Hepatoprotective effect of curcumin and alpha-tocopherol against cisplatin-induced oxidative stress. BMC Complementary & Alternative Medicine 2014;14(1):111.
- 11.Hande KR. Etoposide: four decades of development of a topoisomerase II inhibitor.
  European Journal of Cancer 1998;34(10):1514-21.

- 12.Hande KR. Clinical applications of anticancer drugs targeted to topoisomerase II. Biochimica et Biophysica Acta (BBA)-Gene Structure & Expression 1998;1400(1):173-84.
- 13.Edwards IR, Aronson JK. Adverse drug reactions: definitions, diagnosis, and management. The lancet 2000;356(9237):1255-9.
- 14.McGuire WP, Rowinsky EK, Rosenshein NB, Grumbine FC, Ettinger DS, Armstrong DK, Donehower RC. Taxol: a unique antineoplastic agent with significant activity in advanced ovarian epithelial neoplasms. Ann Intern Med 1989;111(4):273-9.
- 15.Kim HJ, Fan X, Gabbi C, Yakimchuk K, Parini P, Warner M, Gustafsson JÅ. Liver X receptor  $\beta$  (LXR $\beta$ ): A link between  $\beta$ sitosterol and amyotrophic lateral sclerosis– Parkinson's dementia. Proceedings of the National Academy of Sciences 2008;105(6):2094-9.
- 16.Sudhamalla B, Gokara M, Ahalawat N, Amooru DG, Subramanyam R. Molecular dynamics simulation and binding studies of  $\beta$ -sitosterol with human serum albumin and its biological relevance. The Journal of Physical Chemistry B 2010;114(27):9054-62.
- 17.Loizou S, Lekakis I, Chrousos GP, Moutsatsou P. β-Sitosterol exhibits antiinflammatory activity in human aortic endothelial cells. Molecular Nutrition & Food Research 2010;54(4):551-8.
- 18.Sudhamalla B, Gokara M, Ahalawat N, Amooru DG, Subramanyam R. Molecular dynamics simulation and binding studies of  $\beta$ -sitosterol with human serum albumin and its biological relevance. The Journal of Physical Chemistry B 2010;114(27):9054-62.
- Nakamura Y, Yoshikawa N, Hiroki I, Sato K, Ohtsuki K, Chang CC, Upham BL, Trosko JE. β-Sitosterol from psyllium seed husk (Plantago ovata Forsk) restores gap junctional intercellular communication in

Ha-ras transfected rat liver cells. Nutrition & Cancer 2005;51(2):218-25.

- 20.Zhao Y, Chang SK, Qu G, Li T, Cui H. β-Sitosterol inhibits cell growth and induces apoptosis in SGC-7901 human stomach cancer cells. Journal of Agricultural & Food Chemistry 2009;57(12):5211-8.
- 21.Lee JH, Lee JY, Park JH, Jung HS, Kim JS, Kang SS, Kim YS, Han Y. Immunoregulatory activity by daucosterol, a  $\beta$ -sitosterol glycoside, induces protective Th1 immune response against disseminated Candidiasis in mice. Vaccine 2007;25(19):3834-40.
- 22.Rehman MU, Ali N, Rashid S, Jain T, Nafees S, Tahir M, Khan AQ, Lateef A, Khan R, Hamiza OO, Kazim S. Alleviation of hepatic injury by chrysin in cisplatin administered rats: probable role of oxidative and inflammatory markers. Pharmacological Reports 2014;66(6):1050-9.
- 23. Malini T, Vanithakumari G. Antifertility effects of  $\beta$ -sitosterol in male albino rats. Journal of Ethnopharmacology 1991;35(2):149-53.
- 24.Okado-Matsumoto A, Fridovich I. Subcellular distribution of superoxide dismutases (SOD) in rat liver Cu, Zn-SOD in mitochondria. Journal of Biological Chemistry 2001;276(42):388-393.
- 25.Benson AM, Hunkeler MJ, Talalay P. Increase of NAD (P) H: quinone reductase by dietary antioxidants: possible role in protection against carcinogenesis and toxicity. Proceedings of the National Academy of Sciences1980;77(9):5216-20.
- 26.Orlowski M, Meister A. γ-Glutamyl cyclotransferase distribution, isozymic forms, and specificity. Journal of Biological Chemistry. 1973;248(8):2836-44.
- 27. Marklund S, Marklund G. Involvement of the superoxide anion radical in the autoxidation of pyrogallol and a convenient assay for superoxide dismutase. The FEBS Journal. 1974 Sep 1;47(3):469-74.
- 28.Kornberg A. Lactic dehydrogenase of muscle. In: Colowick SP; Methods in

enzymology. New York: Academic Press 1955; 441-443.

- 29. Wright JR, Colby HD, Miles PR. Cytosolic factors which affect microsomal lipid peroxidation in lung and liver. Arch Biochem Biophys 1981; 206:296-304.
- 30.Kraupp-Gras B, Huber W, Taper H, Schulte-Hermann R. Cancer Res1991;51:666-671.
- 31.Benson AM, Hunkeler MJ, Talalay P. Increase of NAD (P) H: quinone reductase by dietary antioxidants: possible role in protection against carcinogenesis and toxicity. Proceedings of the National Academy of Sciences 1980;77(9):5216-20.
- 32.Khan SG, Katiyar SK, Agarwal R, Mukhtar H. Enhancement of antioxidant and phase II enzymes by oral feeding of green tea polyphenols in drinking water to SKH-1 hairless mice: possible role in cancer chemoprevention. Cancer Research 1992;52(14):4050-2.
- 33.Norazalina S, Norhaizan ME, Hairuszah I, Norashareena MS. Anticarcinogenic efficacy of phytic acid extracted from rice bran on azoxymethane-induced colon carcinogenesis in rats. Experimental and Toxicologic Pathology 2010;62(3):259-68.
- 34.Kanter M. Clinical Chemistry. Indianapolis, IN: The Bobber Merrill Company, Inc 1975.
- 35.Jollow DJ, Mitchell JR, Zampaglione N, Gillette JR. Bromobenzene induced liver necrosis: protective role of glutathione and evidence for 3,4-bromobezeneoxide as the hepatotoxic metabolite. Pharmacology 1974;11:151.
- 36.Dalaklioglu S, Genc GE, Aksoy NH, Akcit F, Gumuslu S. Resveratrol ameliorates methotrexate-induced hepatotoxicity in rats via inhibition of lipid peroxidation. Human & Eexperimental Toxicology 2013 :0960327112468178.
- 37.Shiefler WC. Statistics for biological science,2nd edition. Addison, Wesley Pub CoLondon 1980;121.
- 38.Smyth JF, Bowman A, Perren T, Wilkinson P, Prescott RJ, Quinn KJ, Tedeschi M. Glutathione reduces the toxicity and

improves quality of life of women diagnosed with ovarian cancer treated with cisplatin: results of a double-blind, randomised trial. Annals of Oncology 1997;8(6):569-73.

- 39.Feghali JG, Liu W, Van De Water TR. L-N-Acetyl-Cysteine Protection Against Cisplatin-Induced Auditory Neuronal and Hair Cell Toxicity. The Laryngoscope 2001;111(7):1147-55.
- 40. De Jongh FE, Van Veen RN, Veltman SJ, de Wit R, Van der Burg ME, Van den Bent MJ, Planting A, Graveland WJ, Stoter G, Verweij J. Weekly high-dose cisplatin is a feasible treatment option: analysis on prognostic factors for toxicity in 400 patients. British Journal of Cancer. 2003;88(8):1199.
- 41.Miller RP, Tadagavadi RK, Ramesh G, Reeves WB. Mechanisms of cisplatin nephrotoxicity. Toxins 2010;2(11):2490-518.
- 42.Overbeck TL, Knight JM, Beck DJ. A comparison of the genotoxic effects of carboplatin and cisplatin in Escherichia coli. Mutat Res/DNA Repair 1996;362(3):249–59.
- 43.Dasari S, Tchounwou PB. Cisplatin in cancer therapy: molecular mechanisms of action. European Journal of Pharmacology. 2014;740:364-78.
- 44. Karadeniz A, Simsek N, Karakus E, Yildirim S, Kara A, Can I, Kisa F, Emre H, Turkeli M.

Royal jelly modulates oxidative stress and apoptosis in liver and kidneys of rats treated with cisplatin. Oxidative Medicine & Cellular longevity 2011;2011.

- 45. Agarwal A, Balla J, Alam J, Croatt AJ, Nath KA. Induction of heme oxygenase in toxic renal injury: a protective role in cisplatin nephrotoxicity in the rat. Kidney international 1995;48(4):1298-307.
- 46.Afifi MEM. Effect of camel's milk on cisplatin-induced nephrotoxicity in Swiss albino mice. Am J Biochem Biotechnol 2010;6(2):141–7.
- 47. Antunes Lm, Darin Jd, Bianchi. Protective effects of vitamin C against cisplatin-induced nephrotoxicity and lipid peroxidation in adult rats: a dose-dependent study. Pharmacological Research 2000;41(4):405-11.
- 48. Atheer Abbas Yaseen Al-Fatlawi, Majida Malik Meteab Al-Shammari. 249 Rice bran phytic acid protects against methotrexate induced oxidative stress and acute liver injury in rats, Kufa Journal For Veterinary Medical Sciences 2017;1-8.
- 49.Omar HE, Ahmed EA, Abdel-Ghafar S, Mohammed S, Nasser AY. Hepatoprotective effects of vitamin C, DPPD, and L-cysteine against cisplatin-induced oxidative stress in male rats. Journal of Biology and Earth Sciences 2012;2(1):28-36.

Muthanna Medical Journal (MMJ) is the official journal of Muthanna Medical College, a semiannual peer-reviewed online and print journal. The MMJ allows free access (Open Access) to its contents and permits authors to self-archive final accepted version of the articles on any OAIcompliant institutional/subject-based repository. The Journal follows the ICMJE's Recommendations for the Conduct, Reporting, Editing and Publication of Scholarly Work in Medical Journals.



Contact us

Postal Mail Muthanna Medical School, Samawah, Tel: +964 (782) 542-5669 Office's business hours: Sunday-Thursady 9.00 am – 1.00 pm Email: yousif\_ghaly@yahoo.com