# Histological Study of the Isthmus Segment of the Oviduct in Female Turkey at Egg-Laying Stage

Kh. J. Balash Coll. of Vet. Med./ Univ. of Baghdad E. F. AL-Baghdady Coll. of Vet. Med.l/Univ. of Al-Qadisiya.

#### Abstract

The histological pattern of the isthmus segment of the oviduct in laying turkey was conducted on five adult and healthy females. Morphometric measurements were obtained for thickness of mucosa, height and thickness of mucosal folds, epithelial height, and thickness of muscular coat. The result revealed that the mucosa consisted of longitudinal, broad folds carried secondary ones. The epithelial lining was pseudostratified columnar comprised two cell types, ciliated and non-ciliated cells. The glands were tubular coiled branched showing secretory activity, tunica muscularis was well developed and consisted of two layers.

#### Introduction

The term oviduct in the avian is used to describe the entire reproductive duct. Only the left oviduct is present in the adult. The development of the right oviduct of female is totally arrested very early in embryonic life. The left oviduct in the laying bird fills most of the dorsal and caudal part of the left of the coelom (1). Its morphologically and functionally divisible into six regions which infundibulum; magnum; isthmus tubular shell gland (2)or red region (3) shell gland pouch and vagina(4,5), rather five subdivisions infundibulum; magnum; isthmus; uterus ( shell gland) and vagina as (1,6) were divided it. All of these but the vagina are involved in the process of elaboration of albumen, shell membranes and shell around the central yolk mass (7, 8). The isthmus of domestic fowl extends from the non glandular zone, which delimits it from magnum, to the tubular shell gland, which to the naked eye is marked by a distinct color change from off- white to brown (2, 3, 4, and 5). It is a relatively short and its overall diameter is somewhat less than that of the magnum (4, 5). The isthmus, contain a numerous tubular glands for secreting of the shell membrane (9). The present study aims to describe the histological architecture of isthmus wall on female turkey with relation to its egg laying period.

#### **Materials and Methods**

Five adult, healthy female turkey hens at egg -laying period, and about 4-5 kilogram in body weight were used. The birds were sloughed. The body cavity was opened and the oviduct was excised, washed in normal saline for a half an hour then dissected into segments. The region of oviduct (isthmus) was taken. placed and immediately into fixative (formalin 10%) for overnight, then dehydrated in gradient alcohol series and embedded in paraffin.

Section of 5 micrometer were obtained and stained with two types of stains: the first one was Harris Hematoxylin and Eosin (10, 11), and the second stain was periodic acid schift (PAS) (12). Morphometric measurements were obtained using ocular micrometer to demonstrate the thickness, height of mucosal folds and thickness of tunica mucosa at all, moreover, height of epithelium and the thickness of tunica muscularis were also measured.

#### Results

Tunica mucosa appeared with longitudinal, flat and broad folds of the following average length and width

dimensions  $(\pm SD)$  as  $3000 \pm 1.1$ ,  $900\pm 2$  micrometer respectively. The longitudinal oriented interfold crypts were opened to

surface, the folds were clearly separated and carried secondary ones (Fig. 1). The surface epithelium was pseudostratified columnar about  $20\pm0.01$  micrometer in height and comprised two cell types, ciliated columnar cells with apical nuclei and non ciliated secretary cells which have basal nuclei (Fig. 2). The lamina propria was loss connective tissue about  $2980\pm2$  micrometer in thickness extended into the mucosal folds. The glands were tubular branched coiled, ductless and opened

commonly on to the surface. The secretory acini were consisted of 20-25 pyramidal cells filled with secretory granules. The acini were separated by strands of loss connective tissue (Fig. 3). The muscularis was well developed, appeared about 600±2 micrometer in thickness and consisted of two layers: thick circular layer and thin outer longitudinal one separated by rich vascular connective tissue (Fig. 4).the isthmus was covered with a thin serosal layer.

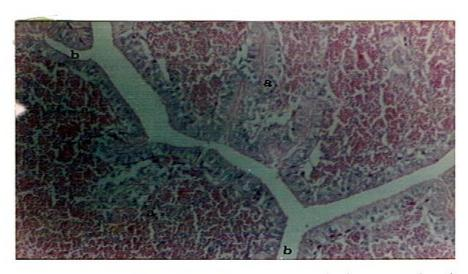

Fig. 1: Isthmus of oviduct of female turkey at egg-laying stage showing a-broad mucosal folds b- longitudinal interfold crypts

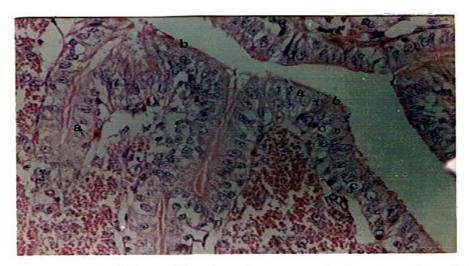

Fig. 2: Isthmus of oviduct of female turkey at egg-laying stage showing a- surface epithelium was pseudostratified columnar

b- ciliated cells

e- non-ciliated cells

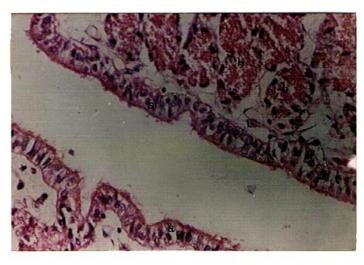

Fig. 3: Isthmus of oviduct of female turkey at egg-laying stage showing a- surface epithelium was pseudostratified columnar b- glandular acini

Fig. 3: Isthmus of oviduct of female turkey
At egg-laying stage showing
a-lamina propria fill with gland
b-Thick inner circular muscular layer

- e- Thin outer longitudinal muscular layer
- d- Vascular connective tissue

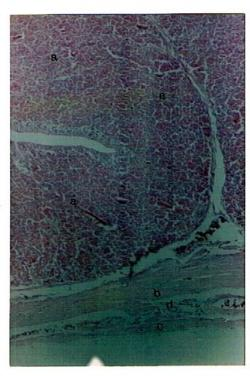

### **Discussion**

The histological examination of isthmus in turkey females at egg-laving stage showed that it consisted of the three usual tunica as elsewhere in the oviduct of the other domestic fowl(2,3,4, 9,13), in piken duck(14) and in mallard duck (15). The presence of mucosal longitudinal flattened folds and interfolds crypts was agreement with the findings of (13) in white Leghorn hen. The present results were revealed that the lining epithelium of the isthmus comprised ciliated and non ciliated cells and the absence of mitochondrial cells which are interspersed between the former cells in domestic fowl (2, 3). The ciliated cells were tall columnar, and appeared to be the prominent throughout the epithelium of similar predominant the isthmus, noticed in the isthmus of white Leghorn hen

by (9). The glands in turkey were appeared as tubular branched coiled, their acini were formed from 20-25 positive PAS secretory cells, as compared with that in the isthmus of domestic fowl, which appeared as tubular branched having acini comprise 4-5 secretory cells (2,5) and of mallard duck. as tubular branched coiled but the acini comprised 9-13 cells (15) The present observation on muscular coat of isthmus in turkey was well developed and consisted of two layers similar to those findings on the laying turkey (16) and mallard duck by (15). The abovarian transport of the egg mass through the infundibulum, magnum, and isthmus is due to peristaltic activity initiated by local distention of the oviductal smooth muscle layer (17).

## References

- 1- King, A.S., and Mclelland, J. (1984): birds: Their structure and function. Bailliere Tindall London Pp.153
- 2- Solomon, S.E. (1975): Studies on the isthmus of the domestic fowl. Br. Poultry .Sic. 16:255-258
- 3- Draper, M.H.; Davidson, M.F., Wyburn, G.M. and Johnston, H.S. (1972): The fine structure of the fibrous membrane forming region of the isthmus of the oviduct of *Gallus domesticus*. *Q.J. Exp. Physiol*. 57: 297-309.
- 4- Hodges, R.D., 1974. Histology of the fowl. London Academic Press. Pp: 344-349
- 5- Solomon, S.E. (1983): Oviduct. In physiology and biochemistry of domestic fowl. Ed. Freedman, B.M. Vol. 4 London and New York Academic Press Pp. 396
- 6- Aitken, R. N. C. 1971. The Oviduct. Pages 1237–1289 in Physiology and Biochemistry of the Domestic Fowl. D. Bell and B. Freeman, ed. Academic Press, New York, NY.

- 7- Davidson, M.F.; Draper, M.H. and Leonard, E.M. (1968): Structure and function of the oviduct of the laying hen. *J Physiol*. 196: 9-11
- 8- Gilbert, A.B. (1967): formation of the egg in the domestic fowl in: advanced in reproductive physiology. 2. Edit. Mclaren, A. London Logos Press. (Cited by El-Habbak, H.A.M. 1990)
- 9- Bakst, M.R. and J.B. Howard, 1975. SEM preparation normal oviduct and observation of the hen's oviduct. Poult Sci., 2: 211-218
- 10- Luna, L. G. 1968. Manual of Histological Staining Methods of the Armed Forces Institute of Pathology. 3rd ed. McGraw- Hill Book Co., New York, NY
- 11- Vacca, L.L. (1985): Laboratory Manual of Histochemistry. 1<sup>st</sup> ed. Raven Press. New York. U.S.A. pp. 118, 139, 182, 275.
- 12 Bancnoft, J. D.; Stevens, A. and Turner, D. R. (1996): Theory and practice of histological

technique.3rEd, Edinburgh London, Melbourne and New York

- 13- Bakst, M.R., 1978. Scanning electron microscopy of the oviductal mucosa apposing the hen ovum. Poult Sci., 57(4): 1065-1069
- H.A.M. 14-El-Habbak, (1990)Histological and some histochemical studies the on oviduct of Pekin ducks. M.V. Sc. Faculty Veterinary Thesis, of Medicine, Cairo University
- 15- Al-Baghdady E.F. (1999): Developmental, Anatomical, and Histological study of the oviduct in

the indigenous ducks (*Anas platyrhyncha*) .Msc. Thesis College of Vet. Med. Baghdad University

- 16- El-Bargeesy, G.H.A. (1990): Studies on the oviduct of laying turkey hens with special reference to its blood supply. Ph. D. Thesis, Faculty of Vet. Medicine, Cairo University.
- 17- Arjamaa, O., and A. Talo. 1983.

  Smooth muscle of the quail oviduct functions as a stretch receptor during ovum transport.

  Biol. Reprod. 29:472–478.

# دراسة نسجية لمنطقة البرزخ من قناة البيض اناث الديك الرومي في مرحلة وضع البيض

خولة جاسم بلاش ايمان فيصل البغدادي كلية الطب البيطري /جامعة بغداد كلية الطب البيطري /جامعة القادسية

# الخلاصة

استخدم في هذا البحث خمس اناث بالغة من الديك الرومي بصحة جيدة وفي مرحلة وضع البيض لدراسة منطقة البرزخ نسيجيا. تم قياس ارتفاع وسمك طيات الغلالة المخاطية فضلا عن سمك الغلالة واجزائها ومعرفة نوع الغدد فيها. تم قياس ارتفاع الظهارة المبطنة, وسمك الغلالة العضلية, اظهرت النتائج ان الطيات مرتفعة وسميكة تحمل العديد من الطيات الثانوية, والظهارة المبطنة عمودية مطبقة كاذبة تتضمن خلايا مهدبة وخلايا افرازية, اما الغدد فهي نبيبية ملفوفة متفرعة نشطة افرازيا. وظهرت الغلالة العضلية متطورة ومكونة من طبقتين.